Muscles additionnels

Opposant du pouce
Rp



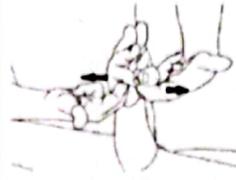

Diaphragme
P



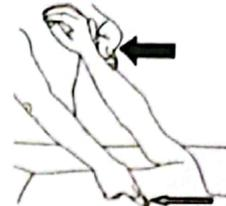

Deltoïde
P



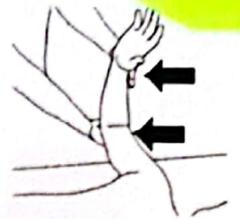

Coraco brachial
P



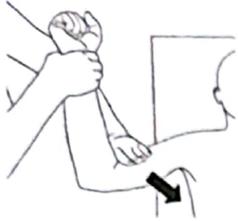

Brachio radial
E



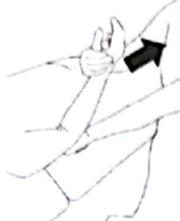

Triceps Brachial
Rp



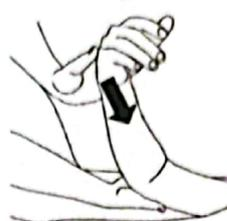

Rhomboïdes
F



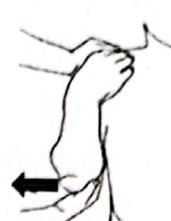

Élévateurs du rachis
E



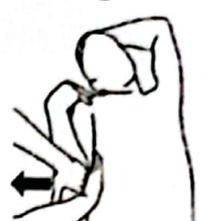

Trapèzes
Rp



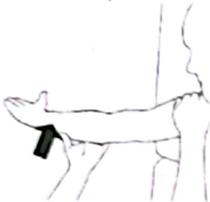

Puis main vers plafond

Trapèze cervical
Rn



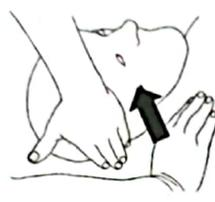

Muscles du cou
E



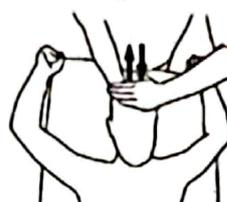

Muscles du cou
E



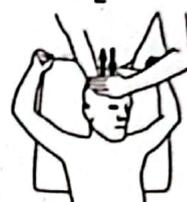

Puis tête complètement tournée

Abdominaux
IG



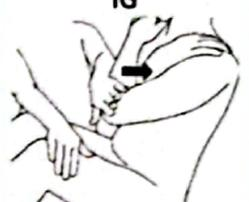

Abdominaux
IG



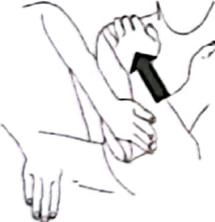

Piriforme
MC



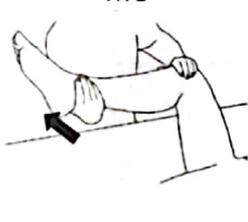

Sartorius
TR



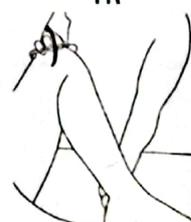

Poplité
VB



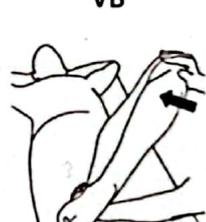

Adducteurs
MC



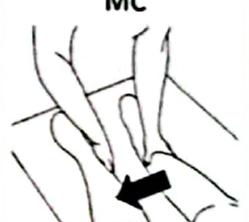

Tibiaux
V



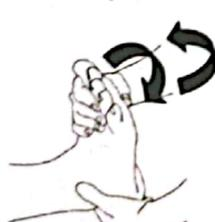

Érecteurs du rachis
V



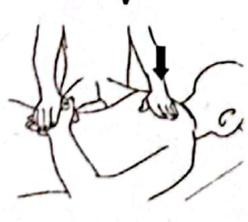

Érecteurs du rachis
V



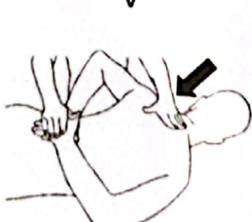

Gracile
TR



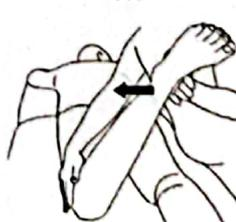

Iliaque
Rn



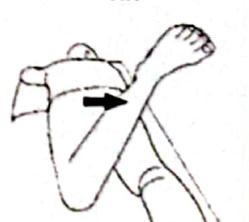

Grand glutéal
MC



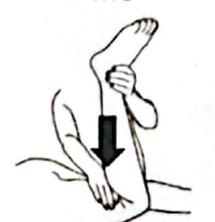

Ischio Jambiers
GI



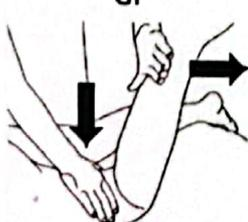

Soléaire
TR



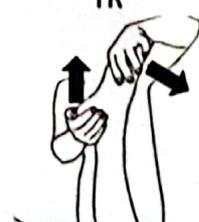

Gastrocnémiens
TR



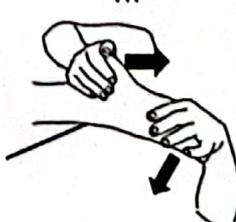

Carré des lombes
GI

